PELVIS—MALE AND FEMALE COMPARISON

Lumbar vertebra #5
 Crest of Ilium
 Fossa of Ilium
 Sacroiliac joint
 Sacrum
 Ischial spine
 Coccyx
 Pubis
 Ischium
 Obturator foramen
 Pubic symphysis
 (Cartilage)



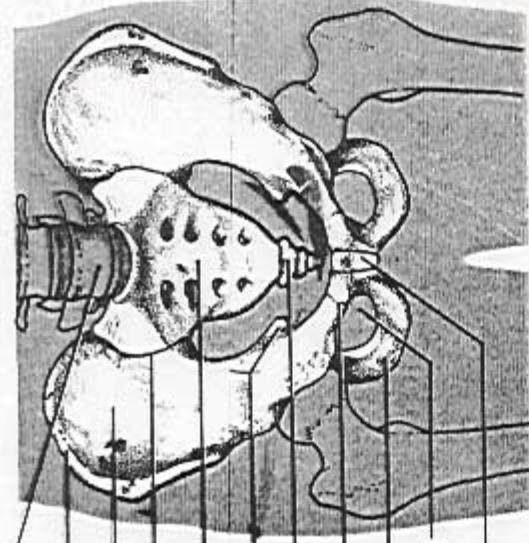

Male

FRONTAL ASPECT

Female



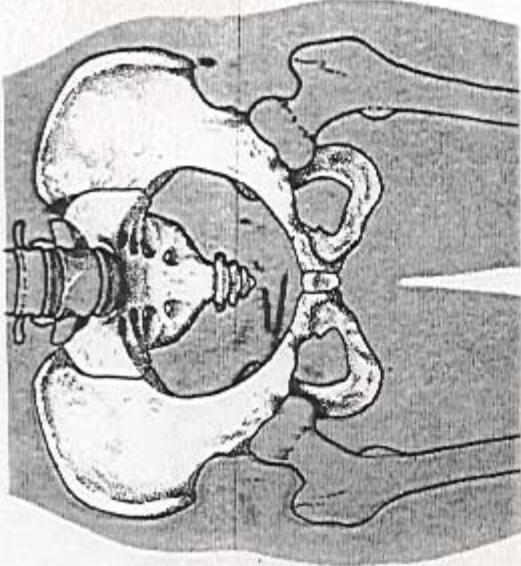

Neural canal
 Sacroiliac joint
 Crest of Ilium
 Sacrum
 Coccyx
 Pelvic cavity
 Ischial spine
 Obturator foramen
 Pubic symphysis

Male
Female
Pubic symphysis

Female

DORSAL ASPECT

DYN. MUSE
 EDITED BY R. L. SCHAFFER, Ph.D.

© WARD'S NATURAL SCIENCE ESTABLISHMENT, Inc. 1965
 Rochester, N.Y.
 Menlo Park, Calif.





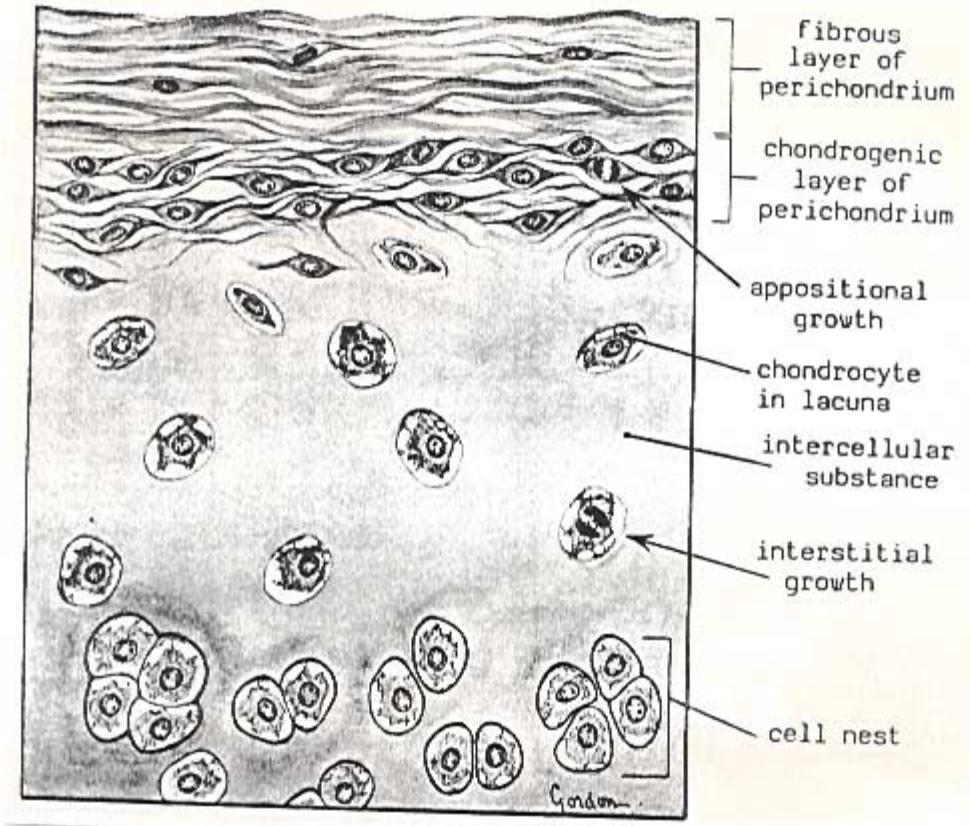

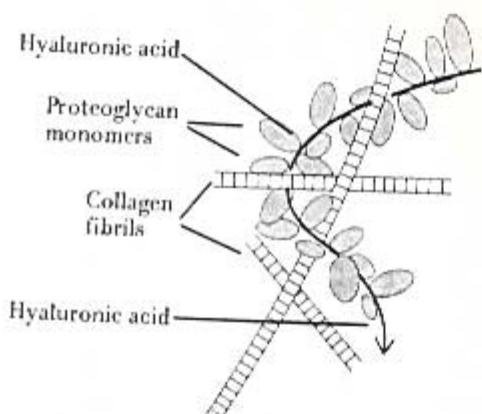

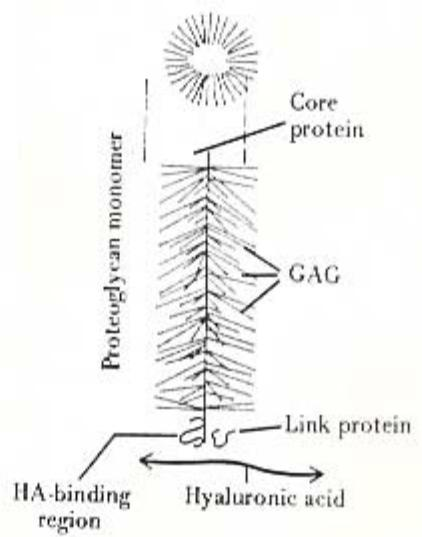

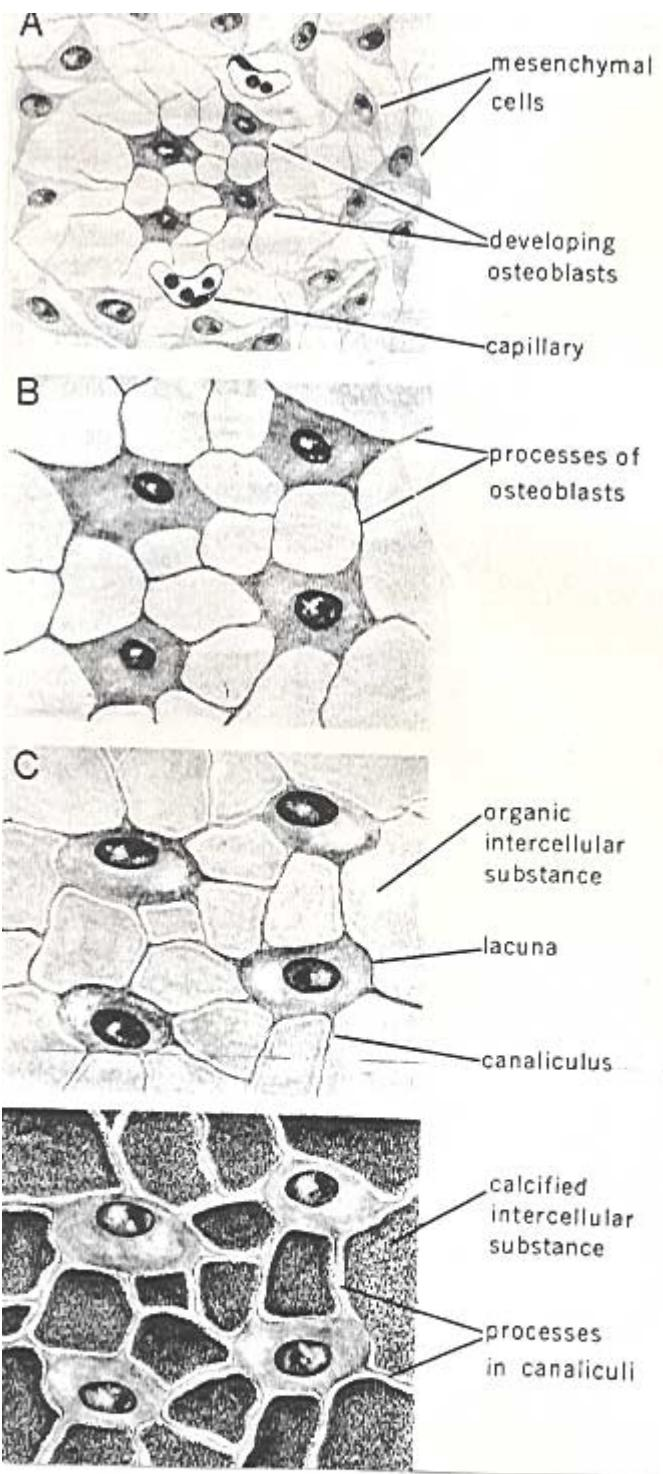

A
decalcified
bone

